RESEARCH ARTICLE

Open Access

Application of three-dimensional reconstruction combined with dial positioning in small pulmonary nodules surgery

Long Zhao^{1,2}, Wenyu Yang^{1,2*}, Ruofeng Hong^{1,2} and Jianbin Fei^{1,2}

Abstract

Background: With the popularization of HRCT and VATS, the incidence of early stage lung cancer is increasing recent years. About 63% of small pulmonary nodules can not be accurately identified in VATS. We use 3-D reconstruction combined with dial positioning to analyze its accuracy and impact on patients undergoing VATS in our hospital.

Method: All patients underwent HRCT scanning and 3-D reconstruction preoperatively to determine the scope of surgery. The precise positional relationship between the nodule and the nearest rib must be recorded. Locate the plane of pulmonary nodule on CT, rotate the plane to make the affected side upwards, take the highest point of pleura as 12 o'clock on the dial, record the corresponding point of the nodule meticulously, mark the pulmonary nodule on the skin of the patient. A 18G indwelling needle was used to puncture through the marker into the visceral pleura. Electrocautery mark was made on the bleeding point of the lung surface. Then wedge resection or segmental resection was made.

Materials and result: From September 2019 to December 2020, 74 patients underwent VATS pulmonary nodule resection in our institute, with an average age of (56.4 ± 11.7) years old. A total of 83 nodules were resected in 74 patients, 23 nodules received segmentectomy and 60 nodules received wedge resection with 16 benign nodules and 67 malignant nodules. The distance between the nodules and pleura was (0–25) mm, with an average of (8.0 ± 3.9) mm. The target nodules were found in all patients, the positioning accuracy was 97.6%. All patients were satisfied with the positioning method, and there was no scar left at the skin puncture point after operation.

Conclusion: 3-D reconstruction combined with dial positioning method can reduce patients' anxiety preoperatively, avoid various complications, reduce hospitalization expenses, and has an acceptable accuracy and short learning curve, which can be further promoted and applied in clinic.

Keywords: 3-D reconstruction, Dial positioning, VATS, Pulmonary nodules

Background

With the popularization of high resolution computed tomography (HRCT) and video assisted thoracoscopic surgery (VATS), the incidence of early stage lung cancer is increasing recent years [1]. When the nodule is less

¹ Cardiovascular Surgery Department, Hwa Mei Hospital, University

Full list of author information is available at the end of the article



© The Author(s) 2021. **Open Access** This article is licensed under a Creative Commons Attribution 4.0 International License, which permits use, sharing, adaptation, distribution and reproduction in any medium or format, as long as you give appropriate credit to the original author(s) and the source, provide a link to the Creative Commons licence, and indicate if changes were made. The images or other third party material in this article are included in the article's Creative Commons licence, unless indicated otherwise in a credit line to the material. If material is not included in the article's Creative Commons licence and your intended use is not permitted by statutory regulation or exceeds the permitted use, you will need to obtain permission directly from the copyright holder. To view a copy of this licence, visit http://creativecommons.org/licenses/by/4.0/. The Creative Commons Public Domain Dedication waiver (http://creativecommons.org/publicdomain/zero/1.0/) applies to the data made available in this article, unless otherwise stated in a credit line to the data.

than 10 mm in the size or more than 5 mm away from the pleura, about 63% of them can not be accurately identified in VATS [2]. How to locate and resect them accurately is the key to treatment [3, 4]. In this study, we use three-dimensional (3-D) reconstruction technique combined with dial positioning to analyze its accuracy and impact on patients undergoing VATS in our hospital.

^{*}Correspondence: mgyang21100@sina.com

of Chinese Academy of Sciences, Ningbo City, China

Materials

From September 2019 to December 2020, 74 patients (28 males and 46 females) underwent VATS pulmonary nodule resection in our institute, with an average age of (56.4 ± 11.7) years old ranging from 26 to 85 years old. Inclusion criteria: (1) patients' nodules were deemed to have VATS; (2) the depth of the nodule from the pleura was more than 5 mm, or the nodule was not visible thoracoscopically; (3) only wedge or segmental resection was reckoned preoperatively. Exclusion criteria: (1) the depth of the nodule from the pleura was more than 30 mm or nodules located near the spine or covered by the scapula or at the apex of the lung; (2) lobectomy was reckoned; (3) extensive adhesion of thoracic cavity was found during operation. This study has been approved by the medical ethics committee of the hospital.

Method

All patients underwent HRCT scanning and 3-D reconstruction with mimics 21.0 software preoperatively to locate the pulmonary nodule and determine the scope of surgery.

1.1 All the patient's HRCT images were downloaded and saved as DICOM (Digital Imaging and Communications in Medicine) format from the PACS (Picture Archiving and Communication Systems) in our hospital, then a 3-D image of lung was reconstructed by mimics 21.0 software. After marking the nodule and



distinguishing the segments, ribs were added on the 3-D image to facilitate the localization of the nodule. The precise positional relationship between the nodule and the nearest rib must be recorded (Fig. 1).

1.2 Locate the plane of pulmonary nodule on horizontal CT (Fig. 2), record the rib or intercostal space of the plane which is not always explicit, it is necessary to translate the plane, for example: the plane is 5 layers below the inferior margin of the 4th rib at the midclavicular line. Then rotate the plane so that the affected side is upward (Fig. 3), take the highest point of pleura as 12 o'clock on the dial, record the corresponding point of the nodule meticulously (Fig. 4).

After anesthesia, patients were positioned laterally with the affected side facing up, draw a line (Line A) through the highest points of the ribs. Mark the rib or intercostal space on the line according to the 3-D reconstruction and CT positioning, draw another line (Line B) perpendicularly through the rib or intercostal space, mark the pulmonary nodule on the second line according to the location of the dial (Fig. 5).

Routine thoracoscopic exploration was carried out after the lung slightly collapsed. A 18G indwelling needle was



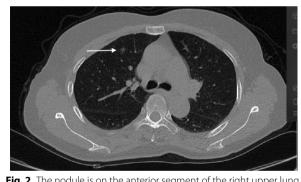

Fig. 2 The nodule is on the anterior segment of the right upper lung lobe

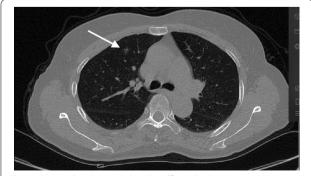

Fig. 3 Rotate the plane, so that the affected side is upward

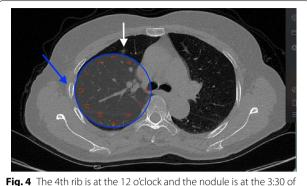

this plane. White arrows indicate the nodule, blue arrow indicates the 4th rib

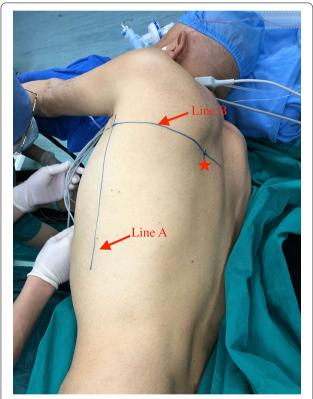

Fig. 5 Line A, through the highest points of the ribs; Line B, the plane in which the nodule located; \bigstar , the marker of the nodule

used to puncture vertically to the body surface from the positioning point into the subpleural. Inflated the lung and pushed the needle in to break the visceral pleura, and then selective ventilation was performed. Electrocautery mark was made on the bleeding point of the lung surface. Then wedge resection or segmental resection was made.

Observation index: (1) The transverse distance between the positioning point and the pulmonary

nodule was recorded, which no more than 2.0 cm was regarded as accurate positioning, while more than 2.0 cm was regarded as positioning deviation. The number of patients with accurate positioning and deviation cases were recorded, and the positioning accuracy was calculated.

(2) 9The postoperative complications were recorded.

Statistical analysis

Data are presented as mean \pm standard deviation with range for continuous variables, unless otherwise indicated. Frequency and percentage are listed for categorical variables.

Results

In 2 patients, squeezing the surrounding lung tissue was needed to find the bleeding point on the visceral pleura after the punctuation. In other patients, electrocoagulation marks were made after the lung collapse directly.

The target nodules were found in all patients, 2 of them were more than 2 cm away from the electrocoagulation point, which means positioning deviation, and the others were less than 2 cm. The positioning accuracy was 97.6%.

A total of 83 nodules were resected in 74 patients (Fig. 6). 23 nodules received segmentectomy and 60 nodules received wedge resection. There were 16 benign nodules and 67 malignant nodules (Table 1). The distance between the nodules and pleura marker was (0-25) mm, with an average of (8.0 ± 3.9) mm (Table 2).

All patients have not experienced anxiety with the positioning method preoperatively, there was no scar left at the skin puncture point after operation and no bleeding, pneumothorax, tumor implantation and metastasis happened. 3-D reconstructions were performed by researchers and the 18G needles were free, compared with traditional positioning method, patients paid no extra fee.

Discussion

At present, the incidence and mortality of lung cancer are still in the first place in malignant tumors [5]. VATS has been fully proved to be effective in removing lesions due to its high safety and minimal invasion [6]. However, due to the limitations of VATS, it is difficult to accurately locate small non-superficial pulmonary nodules, which leads to the occurrence of residual nodules after surgery and jeopardize the prognosis [7]. Therefore, how to locate small pulmonary nodules accurately, efficiently and noninvasively becomes one of the keys to successful operation. Traditional localization of pulmonary nodules are mainly carried out by preoperative puncture, using hookwire, spring coil, or injecting with methylene blue, etc. Due to the shortcomings of falling off, displacement,

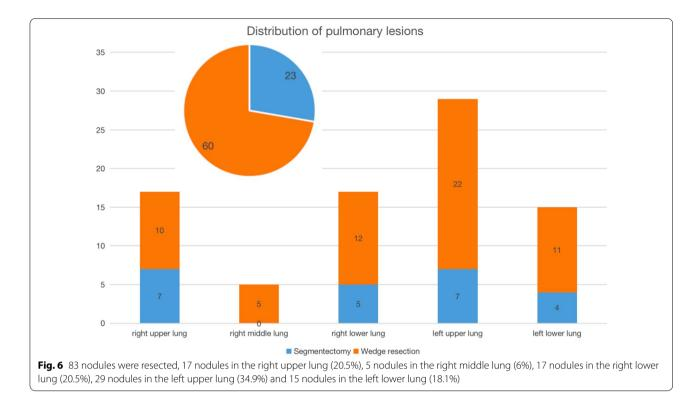

Table 1 There were 16 benign nodules and 67 malignantnodules

	n
Total nodules	83
Benign lesions	
Granulomatous nodule	11
Tuberculosis	1
Inflammatory nodule	4
Malignant lesions	
Invasive adenocarcinoma	25
Minimally invasive adenocarcinoma	30
Adenocarcinoma in situ	7
Squamous cell carcinoma	3
Metastatic lesions	1
Small cell carcinoma	1

bleeding, pneumothorax, tumor implantation and metastasis, or dye dispersion [8-11], a novel positioning method was needed to ease the anxiety of patients who are already nervous before operation and increase the efficiency of operation.

The dial positioning method used in this study is a realtime positioning after anesthesia and thoracotomy, which can effectively avoid hemothorax, pneumothorax, etc. Electrocoagulation marking after puncturing the pleura decrease the risk of tumor planting and diffusion. Positioning was made in the operation room with no need of CT assistance, patients get no exposure of radiation and have less anxiety before surgery compared with those underwent traditional localization. Bleeding point was not found in the visceral pleura of 2 patients after puncturing, which we considered was related to subpleural carbon deposition and pulmonary fibrosis. By slightly squeezing the surrounding lung tissue, bleeding points and bubbles could be observed and electrocoagulation was made. Deviation happened on two patients, the

Table 2 Distance between the nodules and pleura marker

	Right upper lung	Right middle lung	Right lower lung	Left upper lung	Left lower lung	Total
Distance (mm)						
0-10	12	5	13	24	13	67
11-20	4	0	4	5	1	14
21-30	1	0	0	0	1	2

reason we thought may be the non-vertically puncturation to the body surface. Some studies have shown that the accuracy of hookwire puncture positioning can reach 97% [12], the result of our study is comparable. In this study, the satisfaction of patients was investigated and analyzed. The results showed that the patients had no discomfort to the intraoperative puncture and were satisfied with the positioning results. However, this localization method has some limitations. For the deeper located nodules, only the plane can be marked, accurately location could be challengeable. During the operation, pulling the lung tissue may cause inaccurate positioning which may affect the result of wedge resection, while segmental resection is not affected. For obesity and nodules located near the apex of lung or covered by the scapula, the needle may not be able to enter the thoracic cavity due to the angle or length, so it can not be applied. In addition, the sample size of this study is small, which leads to the decrease of the reference value of the results. In the future, more research samples will be included to further confirm the safety and effectiveness of intraoperative body surface localization of pulmonary nodules.

In conclusion, 3-D reconstruction combined with dial positioning method can reduce patients' anxiety preoperatively, avoid various complications caused by puncturing, reduce hospitalization expenses, and has an acceptable accuracy, which can be further promoted and applied in clinic.

Abbreviations

HRCT: Resolution computed tomography; VATS: Video assisted thoracoscopic surgery; 3-D: Three-dimensional; DICOM: Digital Imaging and Communications in Medicine; PACS: Picture Archiving and Communication Systems.

Acknowledgements

Not applicable.

Authors' contributions

LZ reconstructed the images, made the marks and writed the manuscript. WY conducted the operation. RH and JF collected the clinical data. All authors read and approved the final manuscript.

Funding

Not applicable.

Availability of data and materials Yes.

Declarations

Ethics approval and consent to participate

This study has been approved by the medical ethics committee of the hospital.

Consent for publication

Yes.

Competing interests

The authors declare that they have no competing interests.

Author details

¹Cardiovascular Surgery Department, Hwa Mei Hospital, University of Chinese Academy of Sciences, Ningbo City, China. ²Ningbo Institute of Life and Health Industry, University of Chinese Academy of Sciences, Ningbo City, China.

Received: 22 April 2021 Accepted: 29 August 2021 Published online: 08 September 2021

References

- 1. Chen W, Zheng R, Baade PD, et al. Cancer statistics in China, 2015. CA Cancer J Clin. 2016;66(2):115–32.
- Suzuki K, Nagai K, Yoshida J, et al. Video-assisted thoracoscopic surgery for small indeterminate pulmonary nodules: indications for preoperative marking. Chest. 1999;115(2):563–8.
- Ichinose J, Kohno T, Fujimori S, et al. Efficacy and complications of computed tomography-guided hook wire localization. Ann Thorac Surg. 2013;96(4):1203–8.
- Smith CB, Swanson SJ, Mhango G, et al. Survival after segmentectomy and wedge resection in stage I non-small-cell lung cancer. J Thorac Oncol. 2013;8(1):73–8.
- Ferlay J, Soerjomataram I, Dikshit R, et al. Cancer incidence and mortality worldwide: sources, methods and major patterns in GLOBOCAN 2012. Int J Cancer. 2015;136(5):E359–86.
- Naidich DP, Bankier AA, MacMahon H, et al. Recommendations for the management of subsolid pulmonary nodules detected at CT: a statement from the Fleischner Society. Radiology. 2013;266(1):304–17.
- Lacson R, Desai S, Landman A, et al. Impact of a health information technology intervention on the follow-up management of pulmonary nodules. J Digit Imaging. 2017;31(6):19–25. https://doi.org/10.1007/ s10278-017-9989-y.
- Kashiwabara K, Semba H, Fujii S, et al. Preoperative percutaneous transthoracic needle biopsy increased the risk of pleural recurrence in pathological stage 1 lung cancer patients with sub-pleural pure solid nodules. Cancer Invest. 2016;34(8):373–7.
- Barnett J, Belsey J, Tavare AN, et al. Pre-surgical lung biopsy in management of solitary pulmonary nodules: a cost effectiveness analysis. J Med Econ. 2019;22(12):1307–11.
- Hirschburger M, Sauer S, Schwandner T, et al. Extratumoral spiral fixed wire marking of small pulmonary nodules for thoracoscopic resection. Thorac Cardiovasc Surg. 2008;56(2):106–9.
- Vandoni RE, Cuttat JF, Wicky S, et al. CT-guided methylene-blue labelling before thoracoscopic resection of pulmonary nodules. Eur J Cardiothorac Surg. 1998;14(3):265–70.
- 12. Gould MK, Fletcher J, lannettoni MD, et al. Evaluation of patients with pulmonary nodules: When is it lung cancer?: Diagnosis and management of lung cancer, 3rd ed: American college of chest physicians evidence-based clinical practice guidelines. Chest. 2013;143(5):E93–120.

Publisher's Note

Springer Nature remains neutral with regard to jurisdictional claims in published maps and institutional affiliations.