Xu et al. Journal of Cardiothoracic Surgery

CASE REPORT

Open Access

Abnormal origin of the right posterior segmental bronchus: case report and literature review

(2023) 18:230



Tao Xu^{1*}, Hui Ye¹, Wenshu Chen², Zhongwen Jin¹ and Changjin He¹

Abstract

Background With the increasing availability of chest computed tomography (CT), the detection of small pulmonary nodules has become more common, facilitating the development of lung segmental resection. However, anatomical variations of the bronchi are common, particularly in the right upper lobe of the lung.

Case presentation We report a case of thoracoscopic resection of the posterior segment of the right upper lobe of the lung. Preoperatively, the nodule was believed to be located in the superior segment of the right lower lobe. However, intraoperative exploration revealed that the nodule was located in the posterior segment of the right upper lobe, further showing that the bronchi of the posterior segment of the right lung opened into the bronchus intermedius. The procedure was completed uneventfully. Postoperative retrospective three-dimensional (3D) reconstruction of the lung CT images confirmed that the bronchi of the posterior segment of the right upper lobe originated from the bronchus intermedius.

Conclusions This rare case highlights the importance of 3D reconstruction to guide accurate segmentectomy in patients with anatomic variations.

Keywords Three-dimensional reconstruction, Segmentectomy, Variations, Right upper lobe bronchus, Lung cancer

Background

The increasing application of video-assisted thoracoscopic surgery for lung surgery requires accurately determining lung anatomy to prevent severe complications. Postoperative lung function is better preserved during anatomic segmentectomy than lobectomy, with the former garnering great interest [1]. However, because of

*Correspondence:

Tao Xu

240448474@qq.com

¹Department of Thoracic and Cardiac Surgery, Ningde Municipal Hospital Affiliated to Ningde Normal University, Ningde Fujian 352100, China ²Department of Thoracic Surgery, Fujian Provincial Hospital, Shengli Clinical Medical College of Fujian Medical University, Fuzhou Fujian 350001, China the anatomical complexity of the lung, segmentectomy is more technically difficult than standard lobectomy; therefore, proficient knowledge of anatomical variations becomes increasingly important for the general thoracic surgeon. Here, we report the case of a patient with a bronchial variation in the posterior segment (S²) of the right upper lobe who underwent thoracoscopic segmentectomy and lymph node sampling for lung cancer and a literature review.

Case presentation

A 74-year-old female patient presented with an abnormal shadow on chest computed tomography (CT) at a medical checkup and subsequently visited our hospital. Chest CT showed a 17 mm \times 8 mm ground-glass opacity with



© The Author(s) 2023. **Open Access** This article is licensed under a Creative Commons Attribution 4.0 International License, which permits use, sharing, adaptation, distribution and reproduction in any medium or format, as long as you give appropriate credit to the original author(s) and the source, provide a link to the Creative Commons licence, and indicate if changes were made. The images or other third party material in this article are included in the article's Creative Commons licence, unless indicated otherwise in a credit line to the material. If material is not included in the article's Creative Commons licence, unless indicated otherwise in a credit line to the material. If material is not included in the article's Creative Commons licence and your intended use is not permitted by statutory regulation or exceeds the permitted use, you will need to obtain permission directly from the copyright holder. To view a copy of this licence, visit http://creativecommons.org/licenses/by/4.0/. The Creative Commons Public Domain Dedication waiver (http://creativecommons.org/publicdomain/zero/1.0/) applies to the data made available in this article, unless otherwise stated in a credit line to the data.

approximately 30% solid component in the right superior segment (S⁶) (Fig. 1A-C). The patient had undergone radical treatment of right breast cancer staged at pT2N0M0 IIA, followed by four cycles of postoperative adjuvant chemotherapy 11 years prior. All other medical history was unremarkable.

Relevant examinations were performed after admission, and no obvious contraindications to surgery were observed. Because it was difficult to palpable the lesion and the location of lesion was closed to the bronchus, a thoracoscopic right S^6 segmentectomy was planned. We performed thoracoscopic surgery using two ports. We made a 2-cm incision in the 7th intercostal space of the right midaxillary line and a 4-cm incision in the 4th intercostal space of the right anterior axillary line as the observation and operating holes, respectively. Pleural adhesions were observed throughout the thoracic cavity perioperatively. The right lung was found to be divided into three lobes after being released. The horizontal and posterior oblique fissures were poorly developed, and the

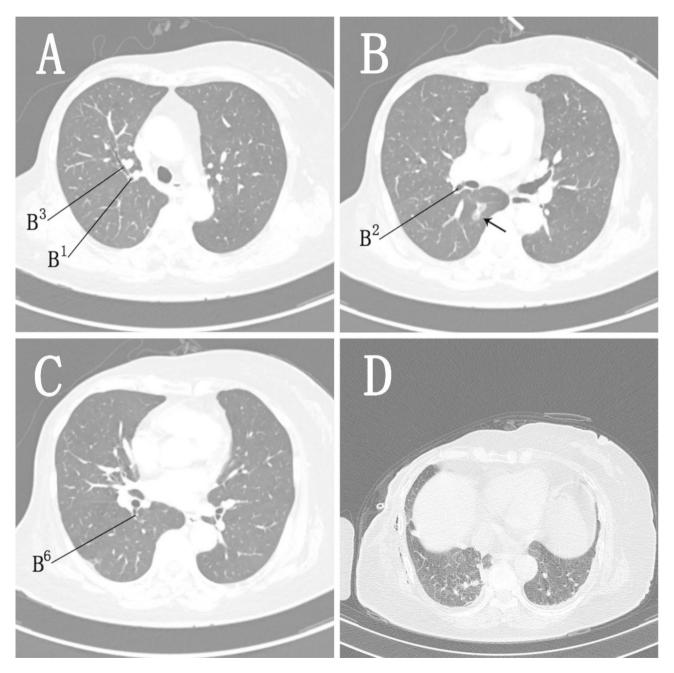

Fig. 1 A+B+C, Preoperative lung CT; a mixed ground-glass nodule (arrow) measuring approximately 17 mm × 8 mm with a CT value of -700 HU was observed in the posterior segment of the right upper lobe. D, Postoperative lung CT. CT, computed tomography

intersegmental plane could not be distinguished. Digital palpation indicated that the nodule was located in a high position, and lifting the right upper lobe revealed the suspected location of the nodule in the upper lobe. The interlobar fissures were separated, and the posterior segmental and superior segmental arteries were located following the pulmonary trunk arteries (Fig. 2A,B). After labelling the nodule on the pleural surface, multiple comparisons were performed, and the nodule was eventually found in the S^2 of the right upper lobe (Fig. 2C). So the recurrent and ascending arteries were dissociated and resected. Then, the posterior segmental bronchus (B^2) was exposed and transected. Finally, the right lung was reventilated with pure oxygen and the intersegmental plane was clear after 20 min. The intersegmental plane was divided along the inflation-deflation line using the endostaplers; thus, resection of the S^2 of the right upper lobe was completed (Fig. 2D). The tumor was 3 cm away from the incisal margin. As intraoperative pathology analysis revealed minimally invasive adenocarcinoma (MIA), hilar lymph node sampling was performed. On postoperative day 2, the right lung was completely redilated on CT (Fig. 1D), and postoperative pathological examination revealed MIA with negative surrounding lymph nodes.

We reviewed lung CT images and performed threedimensional (3D) reconstructions using Mimics Medical 21.0 software postoperatively. It revealed that the B² originated from the bronchus intermedius, the posterior segmental artery (A²) of the right upper lung lobe bifurcated into the A^{2a} and A^{2b} branching from the recurrent and ascending arteries, respectively, and the right superior pulmonary vein had no central vein but a posterior intrasegmental vein (V^{2t}) that travelled below the S² (Fig. 3).

Discussion and conclusions

Pulmonary segmentectomy is one of the most discussed topics in thoracic surgery since it requires an accurate understanding of the targeted lung segment to be successful [2]. However, lung segments frequently exhibit anatomical variations, particularly in the bronchi of the right upper lobe [3, 4]. Here, we reported a case of bronchial variation in the right upper lobe and reviewed the literature on this variation to provide clinical guidance for pulmonary segmentectomy.

Trifurcated and bifurcated bronchi are common anatomical variations in the right upper lobe. The bifurcated type can be classified into the simple $(B^{1+2}, B^3; B^{1+3}, B^2;$ and $B^{2+3}, B^1)$ or intersecting subtypes (B^{1a+2}, B^{1b+3}) and B^{1+2a}, B^{2b+3} whereas the quadrifurcated type is open in the right upper lobe and relatively rare. Contrary to the numerous variations of lobar or segmental bronchial subdivisions, abnormal bronchi originating from the trachea or main bronchi are rarer. For example, the tracheal bronchus, which is a distal or proximal displacement of the bronchus in the right upper lobe, is a variant of proximal bronchial displacement that arises directly from the

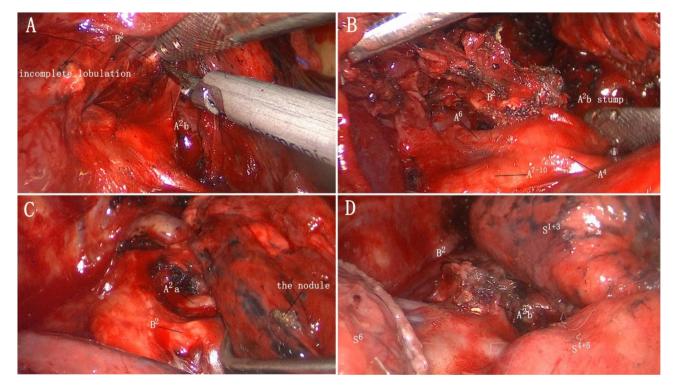

Fig. 2 Patient anatomy during surgery

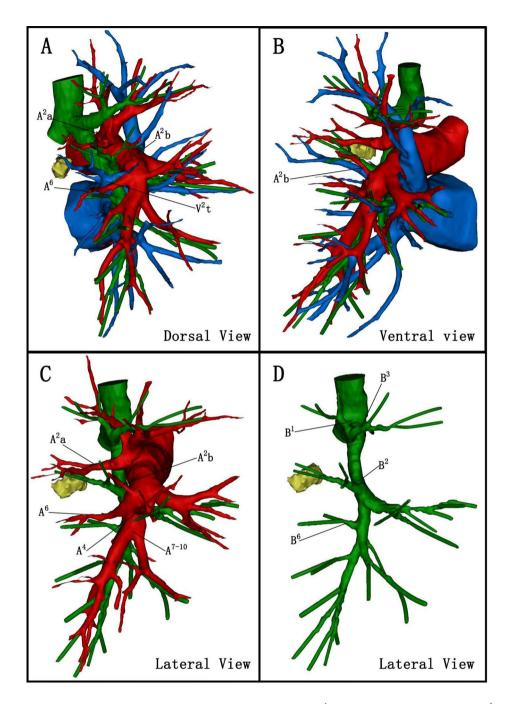

Fig. 3 Three-dimensional reconstruction of the patient. The apical segmental bronchus (B^1) and anterior segmental bronchus (B^3) originate from the right upper lobe bronchus, while the posterior segmental bronchus (B^2) originates from the bronchus intermedius. A^{2a} originates from the posterior recurrent branching artery, A^{2b} originates from the posterior ascending branching artery, and there is no central vein in the right upper pulmonary vein and only a V^{2t} , which enters the left atrium from the posterior aspect of the right lower lobe bronchus. A, dorsal view; B, ventral view; C + D: lateral view

trachea or primary bronchi, proceeding towards the right upper lobe. Conversely, distal displacement of the bronchus in the right upper lobe has been reported [5]. In very rare cases, a segmental bronchus of the lung may be ectopic to the distal or proximal bronchi [6, 7]. Yaginuma previously reported 15 cases of apical segmental bronchus (B^1), which is ectopic to the lateral wall of the trachea or the right main bronchus (Right B^1 Type), and 7 and 11 cases of B^2 and anterior segmental bronchus (B^3), respectively, originating directly posterior to the bronchus intermedius (Right B^2 Type and Right B^3 Type) [7]. In the Right B^2 and Right B^3 Types, abnormal lung lobulations and top pulmonary veins were frequently noted. For the Right B^2 Type, all patients had an incomplete lobulation between the upper and lower lobes; however, no abnormality of the pulmonary artery was observed. We

Table 1 Previously reported anatomical variations of the bronchi in the right upper lobe

	Right upper lobe	Inspection method	Author, Year
Normal findings	Trifurcation B ¹ , B ² , B ³	3DCT;	Nagashima et al. (2015) [3]; Gonlugur et al. (2005) [8]
and most com-		Bronchography	
mon bronchial variations	Bifurcation B ¹⁺² , B ³	3DCT; Bronchography	Nagashima et al. (2015) [3]; Gonlugur et al. (2005) [8]
	Bifurcation B ¹⁺³ , B ²	3DCT; Bronchography	Nagashima et al. (2015) [3]; Gonlugur et al. (2005) [8]
	Bifurcation B^{2+3} , B^1	3DCT; Bronchography	Nagashima et al. (2015) [3]; Gonlugur et al. (2005) [8]
	Bifurcation B ^{1a+2} , B ^{1b+3}	3DCT; Bronchography	Nagashima et al. (2015) [3]; Zhang et al. (2021) [9]
	Bifurcation B^{1+2a} , B^{2b+3}	3DCT; Bronchography	Nagashima et al. (2015) [3]; Zhang et al. (2022) [10]
	Quadrifurcation	3DCT; Bronchography	Nagashima et al. (2015) [3]; Gonlugur et al. (2005) [8]
Rare variations	Tracheal bronchus	Thoracoscopy; Bronchography	Yurugi et al. (2012) [11]; Martín-Ruiz et al. (2021) [4]
	Right upper lobe bronchus ectopic to the interme- diate bronchus	3DCT	Huang et al. (2020) [5]
	B ¹ ectopic to the lateral wall of the trachea or the right main bronchus (Right B ¹ Type))	СТ	Yaginuma (2020) [7]
	B^2 ectopic to the intermediate bronchus (Right B^2 Type)	СТ	Yaginuma (2020) [7]
	B ³ ectopic to the intermediate bronchus (Right B ³ Type)	3DCT	Ghaye et al. (2001) [6]; Yaginuma (2020) [7]

 B^1 =apical segmental bronchus; B^2 =posterior segmental bronchus; B^3 =anterior segmental bronchus; 3DCT=three-dimensional computed tomography; CT=computed tomography

reviewed these anatomical types of bronchi in the right upper lobe (Table 1) and described a Right B² Type that was misdiagnosed.

The patient we reported also had an incomplete lobulation between the right upper and lower lobe, and no abnormality of the pulmonary artery was found. The right superior pulmonary vein had no central vein but a V^{2t} that travelled below the S². In this case, the patient had a nodule located in the S² rather than the S⁶. The B² originated from the bronchus intermedius, and no significant abnormalities were found in the apical and anterior segmental bronchi, whereas the bronchus, which was originally believed to be a subsuperior segment (S*), was the superior segmental bronchus (B⁶). Therefore, a right posterior segmentectomy was performed.

Although the overall surgical procedure was uneventful, it was time-consuming and difficult. However, if this anatomical variation had been better understood before surgery, the surgical approach selection and the intersegmental plane identification would have been more streamlined, and the duration of surgery could have been shortened.

Despite the rarity of bronchial displacement incidence, it may present the risks of bronchovascular injury and difficulties in different lung ventilation processes. Therefore, identifying the displaced bronchi and associated pulmonary lobulations and vascular course abnormalities is important before anatomic segmentectomy. Furthermore, 3D imaging technology can help reveal anatomical variations promptly, particularly the rare types of bronchial branching, and is effective at improving the accuracy and safety of pulmonary segmentectomy.

Abbreviations

- A² posterior segmental artery
- A⁴ lateral segmental artery
- A⁶ superior segmental artery
- A^{7–10} basal segmental artery
- V^{2t} posterior intrasegmental vein
- B¹ apical segmental bronchus
- B² posterior segmental bronchus
- B³ anterior segmental bronchus
- B* subsuperior bronchus
 B⁶ superior segmental bronchus
- B² superior segmental bronchu
- S² posterior segment S⁶ superior segment
- S⁶ superior segment MIA minimally invasive adenocard
- MIA minimally invasive adenocarcinoma
- 3D three-dimensional CT computed tomography

Authors' contributions

Tao Xu wrote the main manuscript text and Hui Ye prepared Figs. 1, 2 and 3. All authors reviewed the manuscript.

Funding

This research did not receive any specific grant from funding agencies in the public, commercial, or not-for-profit sectors.

Data Availability

The datasets used and/or analysed during the current study are available from the corresponding author on reasonable request.

Declarations

Ethics approval and consent to participate Not applicable.

Competing interests

None.

Received: 18 January 2023 / Accepted: 27 May 2023 Published online: 12 July 2023

References

- Tane S, Nishio W, Nishioka Y, Tanaka H, Ogawa H, Kitamura Y, et al. Evaluation of the residual lung function after thoracoscopic segmentectomy compared with lobectomy. Ann Thorac Surg. 2019;108:1543–50.
- Bedetti B, Bertolaccini L, Rocco R, Schmidt J, Solli P, Scarci M. Segmentectomy versus lobectomy for stage I non-small cell lung cancer: a systematic review and meta-analysis. J Thorac Dis. 2017;9:1615–23.
- Nagashima T, Shimizu K, Ohtaki Y, Obayashi K, Kakegawa S, Nakazawa S, et al. An analysis of variations in the bronchovascular pattern of the right upper lobe using three-dimensional CT angiography and bronchography. Gen Thorac Cardiovasc Surg. 2015;63:354–60.
- Martín-Ruiz S, Gutiérrez-Collar C, Forcén V, De Vera E, Bernabé-Barrios MJ, de Blas CS, Konschake M, et al. The bronchial segmentation and its anatomical variations. A clinical-anatomic and bronchoscopy study. Ann Anat. 2021;235:151677.
- 5. Huang L, Wu P, Li W, Chai Y. Combined ectopic variation of the right upper pulmonary vein and bronchus. Ann Thorac Surg. 2020;109:e353–5.
- Ghaye B, Szapiro D, Fanchamps JM, Dondelinger RF. Congenital bronchial abnormalities revisited. Radiographics. 2001;21:105–19.
- Yaginuma H. Investigation of displaced bronchi using multidetector computed tomography: associated abnormalities of lung lobulations, pulmonary arteries and veins. Gen Thorac Cardiovasc Surg. 2019;68:342–9.

- Gonlugur U, Efeoglu T, Kaptanoglu M, Akkurt I. Major anatomical variations of the tracheobronchial tree: bronchoscopic observation. Anat Sci Int. 2005;80:111–5.
- Zhang J, Zhu Y, Li H, Yu C, Min W. VATS right posterior segmentectomy with anomalous bronchi and pulmonary vessels: a case report and literature review. J Cardiothorac Surg. 2021;16:60.
- Zhang J, Li H, Yu C, Zhu Y. Thoracoscopic segmentectomy for right upper lobe with unique anatomic variation. Ann Thorac Surg. 2022;114:e201–3.
- Yurugi Y, Nakamura H, Taniguchi Y, Miwa K, Fujioka S, Haruki T, et al. Case of thoracoscopic right upper lobectomy for lung cancer with tracheal bronchus and a pulmonary vein variation. Asian J Endosc Surg. 2012;5:93–5.

Publisher's Note

Springer Nature remains neutral with regard to jurisdictional claims in published maps and institutional affiliations.