RESEARCH

Open Access

Modified blade: an interventional option in rigid bronchoscopy for non-resectable benign tracheal stenosis

Gaetana Messina^{1*}, Vincenzo Di Filippo¹, Francesca Capasso¹, Maria Antonietta Puca^{1,2,3,4,5}, Beatrice Leonardi¹, Mario Grande¹, Anna Rainone¹, Francesco Leone¹, Giuseppe Vicario¹, Simona De Gregorio², Giuseppe Cerullo², Antonio Ponticiello⁵, Mario Pirozzi³, Stefano Farese³, Alessia Zotta³, Giovanni Natale¹, Giovanni Messina⁴, Giovanni Vicidomini¹, Alfonso Fiorelli¹, Fortunato Ciardiello³ and Morena Fasano³

Abstract

Introduction Benign tracheobronchial stenosis is a abnormal tracheal lumen narrowing that may incur progressive dyspnea and life-threatening hypoxemia. There is no consensus on which patients should be treated with endoscopic or surgical method. This study investigates the outcomes of bronchoscopic dilatation in the treatment of benign tracheal stenosis using a device equipped with a blade to cut the stenotic lesions with dense fibrosis.

Materials and methods The procedure was carried out in an operating room under general anesthesia. All patients were intubated with a Rigid Bronchoscope (RB) placed just above the stenosis. Through Rigid Bronchoscopy combined modalities were used as needed: radial incisions of the mucosal stenosis with blade at the levels of 4, 8 and 12 o'clock, with back and forth movements, then the stenotic area was dilated more easily with a rigid bronchoscope. Dilatation was performed by passing the RB of increasing diameter through stenotic areas and then Balloon dilatation of increasing diameter. There were no complications during the procedure.

Result We conducted an observational, retrospective, single-centre study in the Thoracic Surgery Unit of the University of 'Luigi Vanvitelli' of Naples from November 2011 to September 2021. We included all consecutive patients with benign tracheal stenosis inoperable. During the study period, 113 patients were referred to our department with benign tracheal stenosis inoperable. 61 patients were treated with the blade. During the follow-up, a recurrence of the stenosis was observed in 8 patients in the first month and in 4 patients in the third month. Instead in the patients treated with the use of laser (52 patients), during the follow-up a recurrence was observed in 16 patients in the first month and in 6 patients in the third month; no patient relapsed after 6 months and after 1 year. Long term successful bronchoscopic management with blade was attained by 99% in simple and 93% in mixed stenosis and in complex type stenosis.

Conclusion Our study underlines the importance of the use of the blade in bronchoscopic treatment as a valid conservative approach in the management of patients with inoperable benign tracheal stenosis as an alternative to the use of the laser, reducing the abnormal inflammatory reaction in order to limit recurrences.

Keywords Tracheal stenosis, Modified blade, Rigid bronchoscopy

*Correspondence: Gaetana Messina adamessina@virgilio.it Full list of author information is available at the end of the article



© The Author(s) 2024. **Open Access** This article is licensed under a Creative Commons Attribution 4.0 International License, which permits use, sharing, adaptation, distribution and reproduction in any medium or format, as long as you give appropriate credit to the original author(s) and the source, provide a link to the Creative Commons licence, and indicate if changes were made. The images or other third party material in this article are included in the article's Creative Commons licence, unless indicated otherwise in a credit line to the material. If material is not included in the article's Creative Commons licence and your intended use is not permitted by statutory regulation or exceeds the permitted use, you will need to obtain permission directly from the copyright holder. To view a copy of this licence, visit http://creativecommons.gr/licenses/by/4.0/. The Creative Commons Public Domain Dedication waiver (http://creativecommons.gr/licenses/by/4.0/.

Introduction

Benign tracheobronchial stenosis is a challenging medical condition and abnormal tracheal lumen narrowing that may incur progressive dyspnea and life-threatening hypoxemia. Tracheal stenosis (TS) can affect any level of the trachea from the cricoid cartilage to the main carina, that can impair sufficient airflow and cause severe morbidity. TS may be idiopathic or congenital but most frequently it is secondary to pathologies including malignancies, tracheal trauma, extrinsic compression or iatrogenic, inhalation burns and irradiation; however the most common causes of acquired benign tracheal stenosis are tracheostomy and endotracheal intubation [1]. The loss of regional blood flow following mucosal ischemia and ulceration produced by cuff pressure on the adjacent tracheal wall occurs within the first few hours of intubation. The healing of the damaged region can result in web-like fibrosis within 3–6 weeks; healing determines the formation of a solid fibrous scar responsible for various degrees of stenosis; concentric stenosis is the most common finding [2, 3]. During the bronchoscopic examination, the characteristics of the stenosis were assessed: "Complex stenosis" showed the presence of stenosis segments > 1 cm, malacia, cartilage involvement, and inflammation, while "Simple stenosis" showed the presence of stenosis segments < 1 cm, with involvement limited to the mucosa and absence of malacia and cartilage loss [4]. Bronchoscopic treatment is preferred for simple stenosis, while tracheal sleeve resection may be required for complex lesions [5, 6]. There is still no consensus on which patients should be treated with endoscopic or surgical method. Moreover, both endoscopic and surgical treatments involve many modifications [7]. This study aimed to investigate the outcomes bronchoscopic dilatation for treating benign tracheol stenosis using a device equipped with a blade to cut the stenotic lesions with dense fibrosis to minimize injury of adjacent normal tracheal mucosa.

Material and method

The study was conducted in compliance with the Declaration of Helsinki and all participants signed informed consent from during preoperative communication; the protocol was approved by the Ethics Committee (32655/2021) of the University of 'Luigi Vanvitelli' of Naples.

It was a retrospective study that included all consecutive patients with benign tracheal stenosis in the Thoracic Surgery Unit of the University of 'Luigi Vanvitelli' of Naples from November 2011 to September 2021. All patients were undergoing diagnostic preliminary flexible bronchoscopy, defining type, the localization, and severity of the tracheal stenosis. The type of stenosis was classified as simple, complex or mixed based on the length and the involvement of the tracheal wall cartilages [4] (Fig. 1). The location of stenosis was identified and classified into upper, middle, or lower-third of the trachea stenosis during flexible bronchoscopy [8]. The degree of stenosis was also recorded (0, no stenosis; $1:\leq 25\%$ decrease in the cross-sectional. area; 2: 26-50%; 3: 51–75%; 4: 76–90%; or 5: 91% to complete obstruction) as described in detail by Freitag et all [9, 10].

Axial computed tomography (CT) images of 1 mm thickness were used for stenosis measurement, In the localization where the lumen of the trachea is the smallest in the stenosis area was defined as stenosis size, measurements were made from the edge of the stenosis on the lumen surface to the outside edge of the trachea was defined as tissue.

The procedure was carried out in an operating room under general anesthesia [11] with pre-oxygenation with high flows nasal oxygen therapy about thirty minutes before rigid bronchoscopy, puff of lidocaine spray, using standardized intravenous techniques induction with Propofol 2 mg/Kg, Fentanyl 0.2 mg, Rocuronium 0.6 mg/Kg, Propofol in infusion in syringe pump 4 mg/ Kg/hour [12]. All patients were then intubated with a

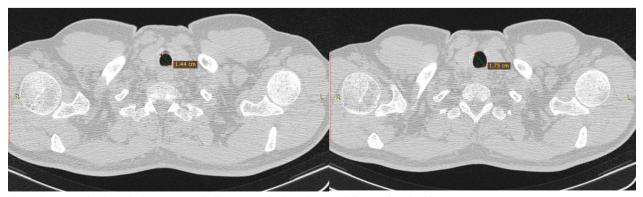

Fig. 1 Benign tracheobronchial stenosis is a challenging medical condition and abnormal tracheal lumen narrowing

rigid bronchoscope. The procedure was performed by a team of thoracic surgeons. The rigid bronchoscope was placed just above the stenosis and held firmly in place [13, 14]; through the working channel the following were introduced: optics, aspirator cannula and modified blade, flexible bronchoscope, dilatation catheter, etc. The study patients were divided into two groups: a group in which we used the blade and a group in which we used the laser to cut the fibrous stenosis. It was a retrospective study, so the two groups were not randomized. They were treated with each modality according to the availability of instruments.

A new device (Fig. 2) designed by us was introduced through the rigid bronchoscope. It is a cylindrical metal handle, about 70 cm long and about 2 mm wide, sterile, in uncoated stainless steel, multipurpose, provided with a blunt proximal end which acts as a handle and a distal portion (Fig. 20 provided with a blade holder n. 3 in stainless steel, in which a blade No. 11 is inserted, disposable, extremely sharp and resistant, straight, triangular in shape, with cutting tip, flat back and parallel to the handle, used for small incisions and precision cuts (Fig. 2). The modified blade has such a caliber that it can be used in bronchoscopes of any size. Under vision the new device was inserted into the operating canal and delicately advanced until the stenosis, orienting the cutting part upwards. We advance the modified blade at the same time as the optics so as to visualize the direction of the blade and the depth of the cut in real time, avoiding damaging the intact tracheal wall and any complications. Through Rigid Bronchoscopy combined modalities were used as needed: radial incisions of the mucosal stenosis with blade were sectioned at the levels of 4, 8 and 12 o'clock, with back and forth movements, delicate, light and extremely precise, advancing the optics synchronously with respect to the blade moments in order to visualize the distal part of the blade, performing the entire procedure under direct vision in real time. Once the points of greatest strength of the stenosis have been reduced, the stenotic area was dilated more easily with a rigid bronchoscope (Figs. 3, 4). Dilatation was performed by passing the RB of increasing diameter through stenotic areas and then Balloon dilatation of increasing diameter [15], thus permitting a satisfactory dilatation of the tracheal stenosis [16]. If the passage of the increased caliber rigid bronchoscope is obstructed, then a further incision is made. Then Balloon dilatation of increasing diameter, thus permitting a satisfactory dilatation of the tracheal stenosis. The balloon (15-16.5-18 mm.) was inflated to a predetermined pressure corresponding to the desired diameter, applying controlled radial pressure to the stricture. Balloon dilatation exerts a radial expansible force in the stenotic area and distributes this force over the entire circumference of the stenosis, avoiding rupture at any point. A diameter of 15 mm can be achieved with a pressure of 4.5 atm, and a diameter of 18 mm with 7 atm (at a length of 5.5 cm).according to the patient's oxygen reserves and saturation during inflation. At the end of the session, we removed the catheter to allow ventilation and to control the result of satisfactory dilatation of the tracheal stenosis.

There were only minimal complications: minimal bleeding treatment with compression exerted by the same bronchoscope. In the other group, the stenosis was treated using Thulep Laser with high pulse emission frequencies (up to 1000 Hz); the dilatation was finally

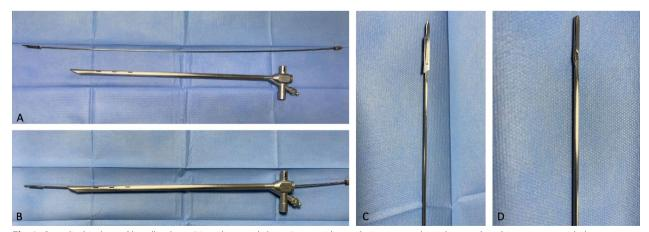

Fig. 2 A a cylindrical metal handle, about 70 cm long and about 2 mm wide, sterile, in uncoated stainless steel, multipurpose, provided with a blunt distal end which acts as a handle and a proximal portion provided with a blade holder; **B** through the working channel the following were introduced: optics, aspirator and endoscopic forceps and new device: 'Modified Blade'; **C**, **D** Proximal portion provided with a blade holder n. 3 in stainless steel, in correspondence with which a blade No. 11 is inserted, disposable, extremely sharp and resistant, straight, triangular in shape, with cutting tip, flat back and parallel to the handle, used for small incisions and precision cuts

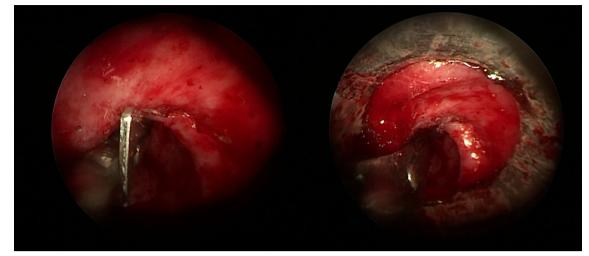

Fig. 3 Radial incisions of the mucosal stenosis with blade were sectioned at the levels of 4, 8 and 12 o'clock, with back and forth movements, delicate, light and extremely precise, then the stenotic area was dilated more easily with a rigid bronchoscope

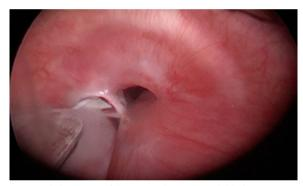

Fig. 4 Radial incisions of the mucosal stenosis with blade were sectioned at the levels of 12 o'clock, with back and forth movements, delicate, light and extremely precise, then the stenotic area was dilated more easily with a rigid bronchoscope

carried out by passing RB of increasing diameter through stenotic areas.

We decided not to use the stent after the first treatment since both the complex and simple stenoses had been well dilated. We positioned the stent in the patients who relapsed.

Repeated procedures were performed in patients that relapsed. They were treated with dilatation and stent 8 patients in the first month and 4 patient in the third month. No one underwent surgical resection, because of their poor general conditions.

Upon awakening, all patients maintained spontaneous breathing with saturation values of about 94-95% $(93 \pm 1.34\%)$.

All the patients were followed with fiberoptic bronchoscopy at 1st, 3rd, 6th, 9th, 12th, 18th, and 24th month after the initial treatment [16, 17].

Statistic analysis

In the group of patients treated with the blade during the follow-up the stenosis relapsed in the first month in 8 patients and in the third month in 4 patients, while in those ones treated with the use of the Laser during the follow-up, in 16 of them relapsed in the first month and in 6 patients in the third month, no patient recurred after six months and after a year. Long term successful bronchoscopic management with blade was attained by 99% in simple and 93% in mixed stenosis and in complex type stenosis.

The Pearson correlation test was used to evaluate the correlation between the use of blade and number of recurrences after treatment in rigid bronchoscopy. [Fig. 5].

A *P*-value < 0.05 was considered statistically significant. MedCalc statistical software (version 12.3; Broekstraat 52,9030 Mariakerke, Belgium) was used for the analysis (Table 1).

Result

We included all consecutive patients with inoperable benign tracheal stenosis. During the study period, 113 patients were referred to our department with benign tracheal stenosis at initial presentation and were enrolled in the study. The stenosis affected the superior third of the trachea in 61 cases (54%), the middle third in 29 cases (26%), the lower third in 23 cases (20%). 68 patients had post intubation stenosis and 45 patients had post tracheostomy stenosis. The mean age of the study population was 69 years (65 ± 5.83 years); 48 were women and 65 were men. The causes of prolonged intubation were

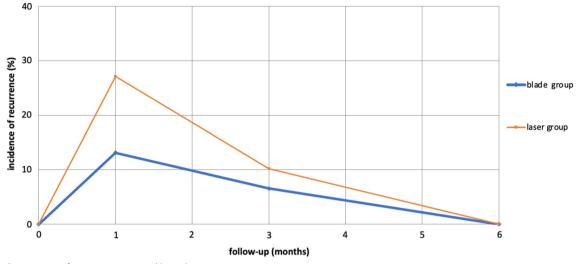

Fig. 5 Recurrences after treatment in rigid bronchoscopy

 Table 1
 The stenosis relapsed during follow-up

Recurrence (months)	Blade (n=61)	Laser (n = 52) P val	
	n (%)	n (%)	
1st	8 (13)	16 (27)	0.16
3rd	4 (7)	6 (10)	0.68
6th	_	_	
12th	_	_	
24th	-	-	
Operating time (min)	18±2.3	35 ± 3.5	< 0.001

as follows: 45 patients with myocardial infarction, 38 patients with respiratory failure, 11 patients with covid pneumonia, 2 patients with post-operative complications from colon resection, 9 strokes, 8 patients for trauma. Regarding the duration of intubation, 60% of Tracheal Stenosis Post Intubation (PITS) cases were intubated for a period of less than 7 days. All patients complained of dyspnea and easy fatigability, 25 patient tirage, 31 patients respiratory failure, 7 patients exertional dyspnea, 18 patients cornace. All patients were judged inoperable

Table 2 The clinical characteristics of the patients

Variables	All patients (n = 113)	PITS (n = 68)	PTTS (n = 45)	<i>P</i> value
Age, years (median)	65±5.83	65.5±5.33	65±5.13	0.66
Sex (male), n (%)	65 (55)	37 (54)	28 (62)	0.46
Myocardial infarction, n (%)	45 (38)	26 (38)	19 (42)	0.67
Respiratory failure	38 (32)	23 (34)	15 (33)	0.91
Covid pneumonia	11 (9)	7 (10)	4 (9)	0.86
Colon resection	2 (2)	2 (3)	0 (0)	0.24
Stroke	9 (8)	5 (7)	4 (9)	0.84
Trauma	8 (7)	3 (4)	5 (11)	0.15
Dyspnea	113	68	45	1
Tirage	25 (21)	15 (22)	10 (22)	1
Exertional dyspnea	7 (6)	4 (6)	3 (7)	0.83
Cornage	18 (15)	11 (16)	7 (16)	1
Complex stenosis	29 (24)	17 (25)	12 (27)	0.81
Simple stenosis	76 (64)	47 (69)	29 (64)	0.58
Mixed stenosis	5 (4)	2 (3)	3 (7)	0.32

due to serious comorbidities: severe heart failure, coagulation disorders, severe respiratory failure. (The clinical characteristics of the patients are presented in Table 2). Amongst the studied population, 29 patients (26%) had complex stenosis, presence of stenosis segments > 1 cm, accompanied by cartilage involvement, malacia, and inflammation; while 76 patients (67%) had simple < 1 cm, with involvement limited to the mucosa and absence of malacia and cartilage loss and 8 patients (7%) had mixed stenosis. The degree of residual lumen and the length of a simple tracheal stenosis were 25.3% and 0.91 cm (range, 0-1 cm), respectively. The degree of residual lumen and lengths of the complex tracheal stenosis were 18.5% and 2.8 cm (range, 1-3 cm), respectively. In total, 201 rigid and 452 flexible bronchoscopic procedures were performed in patients with complex and simple stenoses. 61 patients were underwent radial incisions of the mucosal stenosis with blade No. 11 sectioned at the levels of 4, 8 and 12 o'clock, while 52 patients the treatment of the stenosis was carried out with methods combined with the use of the laser and and dilatation by passing the RB of increasing diameter through stenotic areas. The dilatation of the stenosis in the patients in which the blade was used was easier and faster than in those ones in which the laser was used (23 min vs. 35 min); Then in all patients dilatation was completed by balloon dilatation of increasing diameter. Post-procedural complications were relatively minor and manageable: no severe intra-procedural complications nor bleeding neither respiratory failure nor pneumomediastinum or nor mortality were observed. Surveillance bronchoscopy was carried out routinely at regular intervals (1, 3, 6, 12, 18, 24 months). In the group of patients treated with the blade during follow-up the stenosis relapsed in the first month in 8 patients and in the third month in 4 patients, while in the patients treated with the use of the Laser during follow-up in 16 patients relapsed in the first month and in 6 patients in the third month, no patient recurred after six months and after a year. Long term successful bronchoscopic management with blade was attained by 99% in simple and 93% in mixed stenosis and in complex type stenosis. We considered as successful the bronchoscopic treatment that did not relapse and did not require any additional intervention or the positioning of a stent.

Discussion

Currently there is no definitive consensus on the management of tracheal stenosis. Interventional bronchoscopy includes laser, stenting and mechanical dilatation, the application of which in tracheal surgery has increased in recent years [18, 19]. Literature data show that only simple stenosis, including cases of granuloma or thin weblike stricture, can be permanently removed by dilatation, laser treatment, or laser-assisted mechanical dilatation; while, the benefit in more complex lesions is temporary, with frequent recurrences [20, 21], with the need to repeat procedures and the risk of the widening diseased segment [22]. Today, tracheal resection of the stenotic part of the airway followed by end-to-end anastomosis is the gold standard for the management of benign TS [23-25]. Respiratory, neurological, and cardiovascular comorbidities are major barriers to surgery. However, optimal management is not universally standardized, and therefore remains controversial. In cases not amenable to surgery, bronchoscopic management of tracheal stenosis is an alternative to surgery [26], and endoluminal treatment can play an important role in the management of both simple and complex cases of tracheal stenosis [27]. As reported by previous studies, excessively long benign tracheal stenosis (approximately 50% or more of the entire tracheal length) [28], as well as the consequences of head injury, respiratory failure, neurosurgery, cardiovascular disease, or other debilitating diseases [29], represent absolute contraindications. To surgical management. Galluccio et al. reported 69% success for complex tracheal stenosis treated primarily with laser resection [30]. Similarly, Cavaliere et al. indicated good results in the treatment of both simple and complex tracheal strictures.

Therefore, in cases of surgical ineligibility, endoscopic treatment may potentially be a good choice even for complex stenosis, at least as a bridge to operative treatment. Argon plasma coagulation was the most commonly used bronchoscopic treatment for complex stenoses, followed by diode laser treatment and cryotherapy.

Surgically, the laser can be used to "cut" tissue, and indeed the CO2 laser is frequently used for the treatment of subglottic tracheal stenosis. The CO2 laser is also a "line of sight" laser, and the laser pulse will travel until it is absorbed by tissue or another protective material (such as a saline-soaked sponge). However, the use of laser resection has been reported to be associated with a higher recurrence rate in cases of complex tracheal strictures. At the present time, almost all medical application of lasers relates to thermal interaction mechanisms—the conversion of optical radiation energy into heat and the resulting coagulation or vaporization of the heated tissue.

The Argon -laser is suited chiefly for coagulation of blood vessels. Because of the strong absorption of its blue and green radiation in hemoglobin. As a consequence of its relative low absorption and scattering the Nd:YAGlaser beam penetrates deeper into the tissue, and therefore it presents itself for deep coagulation of tissue. This type of laser also may be used for cutting, mainly in such cases where a thick zone of necrosis is desirable, for instance for cutting tissue rich in blood, because the induced shock wave causes destruction of tissue [31, 32] Therefore, the laser can lead to excessive and aberrant wound healing, due to deregulation of one of the three phases of healing, leading to a state of chronic localized inflammation, accumulation of fibroblasts [36] and connective tissue and subsequent possibility of recurrence of the stenosis. The use of the blade instead induces a more physiological wound healing process through the phases of hemostasis, inflammation, proliferation, and remodeling, without excessive wound healing. Therefore, in our experience we have observed that the use of the blade in benign tracheal stenosis reduces recurrences.

Our experiences suggest that the blade is an ideal instrument to establish the airway. The blade is inserted directly into the working channel, and its tip is directly visualized by rigid bronchoscopy. Thus, its direction and location can be confirmed within the tracheal lumen. To ensure the blade is directed towards the site of stenosis, the rigid bronchoscope is used as directional guidance for the blade to cut the strongest points of the stenosis. Therefore, we can prevent the complications and damage to the adjacent tissues. In our study, all patients with tracheal stenosis achieved recanalization using a blade, it is a promising and effective treatment for complete tracheal stenosis. The novel approach provides a basis for further therapies such as dilatation and gives the patients an opportunity for restored airway patency, which can improve their quality of life. It is less invasive and more beneficial to patients compared to open surgery and conventional interventions.

Conclusion

Bronchoscopic treatment is not only a palliative alternative to surgery, but should be considered as a viable option for selected cases of complex tracheal stenosis. Our study underlines the importance of the use of the blade in bronchoscopic treatment as a valid conservative approach in the management of patients with tracheal stenosis as an alternative to the use of the laser, reducing the abnormal inflammatory reaction in order to limit recurrences as much as possible. However, further studies are needed to corroborate our data.

Acknowledgements

This work was supported by University of Campania Luigi Vanvitelli.

Author contributions

Writing—original draft Messina Gaetana; writing—review and editing NA; data curation LF and FS; formal analysis LB, ZA and MG; investigation GM; methodology RA and DGS; supervision BM; validation OG and NG; software CG; resources PM and FA; conceptualization VG and CF; Project administration FM.

Funding

This research received no external funding.

Availability of data and materials

Data is contained within the article.

Declarations

Informed consent

Informed consent was obtained from all subjects involved in the study.

Competing interests

The authors declare no conflict of interests.

Author details

¹Thoracic Surgery Unit, Università Degli Studi Della Campania "Luigi Vanvitelli", Via Pansini 5, 80131 Naples, Campania, Italy. ²Highly Specialized Medical-Surgical Department, Università Degli Studi Della Campania "Luigi Vanvitelli", Naples, Campania, Italy. ³Oncology, Department of Precision Medicine, Università Della Campania "L. Vanvitelli", Naples, Campania, Italy. ⁴Nutrition Science, University of Foggia, Foggia, Italy. ⁵Pneumology Unit, Hospital of Caserta, Caserta, Italy.

Received: 13 June 2023 Accepted: 30 January 2024 Published online: 08 February 2024

References

- Puchalski J, Musani AI. Tracheobronchial stenosis: CAUSES and advances in management. Clin Chest Med. 2013;34:557–67.
- Gelbard A, Francis DO, Sandulache VC, Simmons JC, Donovan DT, Ongkasuwan J. Causes and consequences of adult laryngotracheal stenosis. Laryngoscope. 2015;125(05):1137–43.
- Yoon SB, Park YW, Cheon MJ, Koh YM, Park S, Kim SJ, Lee SH. Palliation of postintubation tracheal stenosis using insulation-tipped diathermic knife 2: a case report. Med Princ Pract. 2016;25:90–2.
- Fiorelli A, Messina G, Santoriello C, Santini M. Endobronchial ultrasound for benign tracheal stenosis. Thorac Cardiovasc Surg. 2019;67(3):232–4.
- Dalar L, Karasulu L, Abul Y, et al. Bronchoscopic treatment in the management of benign tracheal stenosis: choices for simple and complex tracheal stenosis. Ann Thorac Surg. 2016;101:1310–7.
- Terra RM, Bibas BJ, Minamoto H, et al. Decannulation in tracheal stenosis deemed inoperable is possible after long-term airway stenting. Ann Thorac Surg. 2013;95:440–4.
- Melkane AE, Matar NE, Haddad AC, et al. Management of postintubation tracheal stenosis: appropriate indications make outcome differences. Respiration. 2010;79:395–401.
- Brigger MT, Boseley ME. Management of tracheal stenosis. Curr Opin Otolaryngol Head Neck Surg. 2012;20(6):491–6.
- Amat B, Esselmann A, Reichle G, Rohde HJ, Westhoff M, Freitag L. The electrosurgical knife in an optimized intermittent cutting mode for the endoscopic treatment of benign web-like tracheobronchial stenosis. Arch Bronconeumol. 2012;48:14–21.
- Murgu SD, Colt HG. Combined optical coherence tomography and endobronchial ultrasonography for laser-assisted treatment of postintubation laryngotracheal stenosis. Ann Otol Rhinol Laryngol. 2013;122:299–307.
- Fiorelli A, Messina G, Pecoraro A, Santini M. Does airway metallic stent limit additional treatments in patients with malignant airway stenosis? General Thorac Cardiovasc Surg. 2022;70(2):206.
- Sinacori JT, Taliercio SJ, Duong E, Benson C. Modalities of treatment for laryngotracheal stenosis: the EVMS experience. Laryngoscope. 2013;123(12):3131–6.
- Bacon JL, Leaver SK, Madden BP. Six year experience with rigid bronchoscopy: complications, indications and changing referral patterns. Thorax. 2012;67:A151–2.

- Fiorelli A, Messina G, Frongillo E, Accardo M, Montella M, Panarese I, Franco R, Santini M. The use of ultrasound in detecting and defining ground-glass opacities: results of an ex vivo evaluation. Interact Cardiovasc Thorac Surg. 2018;26(4):551–5581.
- Fiorelli A, Messina G, Santini M, Ferraro F. Percutaneous dilation tracheostomy in a patient with tracheal stent. Interact Cardiovasc Thorac Surg. 2021;33(4):654–6.
- Glikson E, Abbass A, Carmel E, et al. Endoscopic management of benign laryngo-tracheal stenosis: balloon vs. rigid dilatation. Isr Med Assoc J. 2021;23(5):297–301.
- Xiong X, Xu L, Fan L, Cheng D, Zheng B. Long-term follow-up of selfexpandable metallic stents in benign tracheobronchial stenosis: a retrospective study. BMC Pulm Med. 2019;19(1):33.
- Jeong BH, Um SW, Suh GY, et al. Results of interventional bronchoscopy in the management of postoperative tracheobronchial stenosis. J Thorac Cardiovasc Surg. 2012;144:217–22.
- Fiorelli A, Messina G, Fiorito R, Martone M, Ferraro F, Santini M. Endotracheal tube for relocating dislocated airway stent: a case report. Shanghai Chest. 2022;6:1–5.
- Lim SY, Kim H, Jeon K, et al. Prognostic factors for endotracheal silicone stenting in the management of inoperable post-intubation tracheal stenosis. Yonsei Med J. 2012;53(3):565–70.
- Kim SC, Kim SH, Kim BY. Successful decannulation of T-tubes according to type of tracheal stenosis. Ann Otol Rhinol Laryngol. 2010;119:252–7.
- D'Andrilli A, Venuta F, Rendina EA. Subglottic tracheal stenosis. J Thorac Disease. 2016;8(Suppl 2):S140.
- Nakache G, Primov-Fever A, Alon EE, Wolf M. Predicting outcome in tracheal and cricotracheal segmental resection. Eur Arch Otorhinolaryngol. 2015;272(6):1471–5.
- Bourinet V, Raguin T, Fortin M, Chetrit E, Guinde J, Laroumagne S, et al. Experience with transcordal silicone stents in adult laryngotracheal stenosis: a bicentric retrospective study. Respiration. 2018;95(6):441–8.
- Hinni ML, Zarka MA, Hoxworth JM. Margin mapping in transoral surgery for head and neck cancer. Laryngoscope. 2013;123(05):1190–8.
- Fiorelli A, Poggi C, Ardò NP, Messina G, Andreetti C, Venuta F, Rendina EA, Santini M, Loizzi M, Serra N, Sollitto F. Flow-volume curve analysis for predicting recurrence after endoscopic dilation of airway stenosis. Ann Thorac Surgery. 2019;108(1):203–10.
- Aydogmus U, Kis A, Ugurlu E, Ozturk G. Superior strategy in benign tracheal stenosis treatment: Surgery or endoscopy? Original thoracic. Thorac Cardiovasc Surg. 2020;69(08):756–63.
- Karapantzos I, Karapantzou C, Zarogoulidis P, Tsakiridis K, Charalampidis C. Benign tracheal stenosis a case report and up to date management. Ann Transl Med. 2016;4(22):451.
- Emam W, Mostafa Y, Madkour A, et al. Bronchoscopic management as an alternative treatment in non-operable benign tracheal stenosis. Int J Clin Pract. 2021;75:e14058.
- Galluccio G, Lucantoni G, Battistoni P, et al. Interventional endoscopy in the management of benign tracheal stenoses: definitive treatment at long-term follow-up. Eur J Cardiothorac Surg. 2009;35(3):429–33.
- Wahidi MM, Unroe MA, Adlakha N, Beyea M, Shofer SL. The use of electrocautery as the primary ablation modality for malignant and benign airway obstruction. J Thorac Oncol. 2011;6:1516–20.
- Özdemir C, Sökücü SN, Karasulu L, et al. Placement of self-expandable bifurcated metallic stents without use of fluoroscopic and guidewire guidance to palliate central airway lesions. Multidiscip Respir Med. 2016;11:15.
- Dutau H, Breen DP. Endobronchial laser treatment: an essential tool in therapeutic bronchoscopy. Eur Respir Monogr. 2010;48:149–60.
- Verret DJ, Jategaonkar A, Helman S, Kadakia S, Bahrami A, Gordin E, Ducic Y. Holmium laser for endoscopic treatment of benign tracheal stenosis. Int Arch Otorhinolaryngol. 2018;22:203–7.
- Roy S, Smith LP. What does it take to start an oropharyngeal fire? Oxygen requirements to start fires in the operating room. Int J Pediatr Otorhinolaryngol. 2011;75(02):227–30. https://doi.org/10.1016/j.ijporl.2010.11. 005.
- Wang PH, Huang BS, Horng HC, Yeh CC, Chen YJ. Wound healing. J Chin Med Assoc. 2018;81(2):94–101.

Publisher's Note

Springer Nature remains neutral with regard to jurisdictional claims in published maps and institutional affiliations.