**Open Access** 



# Right anterolateral thoracotomy: an attractive alternative to repeat sternotomy for high-risk patients undergoing reoperative mitral and tricuspid valve surgery

Hailong Cao, Qing Zhou, Fudong Fan, Yunxing Xue, Jun Pan and Dongjin Wang\*

# Abstract

**Background:** Reoperative cardiac valve surgery via sternotomy is associated with a substantial morbidity and mortality. This study evaluated the right anterolateral thoracotomy for high-risk patients undergoing mitral and tricuspid valve redo procedures.

**Methods:** Out of a series of 173 patients undergoing redo cardiac valve surgery, 24 patients were reoperative via the right anterolateral thoracotomy as the high-risk group on the basis of the proximity of the heart and great vessels to the sternum and the presence and location of patent bypass grafts.

**Results:** In all cases, sternotomy was avoided. The mitral valve and tricuspid valve were replaced in 4 and 19 patients and repaired in 1 and 2 patients, respectively. Moreover, left atrial folding was performed in 5 patients. Mortality was 8. 3%. All other patients had uneventful outcomes and normal valve function at follow-up.

**Conclusions:** Reoperative cardiac valve surgery can be performed safely using the right anterolateral thoracotomy in high-risk patients. It offers enough exposure. It minimizes the need for cardiac dissection, and thus, the risk for injury. Avoiding a high-risk resternotomy increases patients comfort and safety of redo mitral and tricuspid valve surgery.

Keywords: Right anterolateral thoracotomy, Reoperation, Mitral and tricuspid valve surgery, High-risk

# Background

Reoperative cardiac valve surgery through a median sternotomy continues to be a common surgical approach but is technically challenging. It has several associated risks including injury to the right ventricle, injury to patent coronary artery bypass grafts and bleeding, thereby increasing operative morbidity and mortality [1]. In the setting of reoperative cardiac surgery, the redosternotomy had been proven to be one of the most dangerous phases of the operation, particularly for patients with huge heart or firm and gapless adhesion [1, 2].

\* Correspondence: gldjw@163.com; shuqu\_1982@sina.com Department of Thoracic and Cardiovascular Surgery, the Affiliated Drum Tower Hospital of Nanjing, University Medical School, 321 Zhongshan RD, Nanjing 210008, China

Several protective strategies have been described for reoperative cardiac valve surgical procedures, including femoral vessel exposure before sternotomy [3], prophylactic initiation of cardiopulmonary bypass [1], and a right thoracotomy approach [4-6]. Rountine computed tomography scanning is performed to visualize the relationship of the mediastinal contents to the sternum and to identify the patients at risk for injury during reentry [7]. However, it still cannot rule out accidental injury during sternotomy [3]. Moreover, potential postoperative complications, such as mediastinitis, sternal dehiscence, and phrenic nerve injury, have been reported [8]. Therefore, we herein present our experience that reoperative mitral and tricuspid valve surgery can be performed safely using the right anterolateral thoracotomy in highrisk patients.



© The Author(s). 2017 **Open Access** This article is distributed under the terms of the Creative Commons Attribution 4.0 International License (http://creativecommons.org/licenses/by/4.0/), which permits unrestricted use, distribution, and reproduction in any medium, provided you give appropriate credit to the original author(s) and the source, provide a link to the Creative Commons license, and indicate if changes were made. The Creative Commons Public Domain Dedication waiver (http://creativecommons.org/publicdomain/zero/1.0/) applies to the data made available in this article, unless otherwise stated.

# Methods

# Patient enrollment

From December 2012 to July 2016, 173 patients underwent redo cardiac valve surgery at department of thoracic and cardiovascular surgery in the Affiliated Drum Tower Hospital of Nanjing University Medical School. All of these patients had at least one prior operation that had been performed via a median sternotomy. All included patients had given written informed consent for their detail clinical data. Twenty four high-risk patients were chosen the right anterolateral thoracotomy, others were reoperative via the primary median sternotomy. The study was conducted according to the Helsinki Declaration and approved by the ethics committee of Nanjing University.

## Definition of high-risk patients

(1) proximity (<5 mm) of right atrium or ventricle to the sternum (Fig. 1a, b); (2) previously placed bypass graft crossing midline with <1 cm distance from the posterior surface of the sternum, or fixed to the sternum (lack of movement on angiography); (3) proximity of ascending aorta to the sternum (<5 mm); (4) history of mediastinitis, >2 sternotomies, chest radiation; (5) severe pulmonary hypertension, severe dilated right ventricle; (6) reoperation within 6 months from the last operation [2].

#### **Operation technique**

Under general anesthesia with a single or dual lumen endotracheal tube, the patients were positioned in a 30° anterior oblique positionafter the fourth rib has been marked anteriorly. External defibrillation pads were placed. After the right anterolateral thoracotomy was performed through the right fourth intercostalspace via an approximate 12 cm incision (Fig. 1c), cardiopulmonary bypass was initiated using cannulation through right femoral artery, right femoral vein and superior vena cava under transesophageal echocardiography guidance. In case of pleural adhesions due to prior surgery, the right lung had to be dissected from the pericardium. The operative field was filled with carbon dioxide gas at the rate of 5 L/min throughout the surgery. After beginning cardiopulmonary bypass, dissection of the ascending aorta for conventional aortic cross-clamping was initially attempted in all patients. Twenty two patients underwent cardiopulmonary bypass with a mild hypothermia (32 °C to 34 °C), antegrade cold blood high potassium cardioplegic arrest. Two patients were cooled to 24 °C and induced ventricular fibrillation to perform the surgery under continued retrograde perfusion via coronary sinus for failure to dissect the ascending aorta.

## Statistical analysis

Statistical analysis was performed using SPSS, version 15.0 (SPSS, Chicago, IL). Continuous variables are expressed as mean  $\pm$  SD. Categoric variables are presented as number and proportions.

# Results

## **Patient characteristics**

The demographic data of the patients are shown in Table 1. We studied 24 patients from this series (11

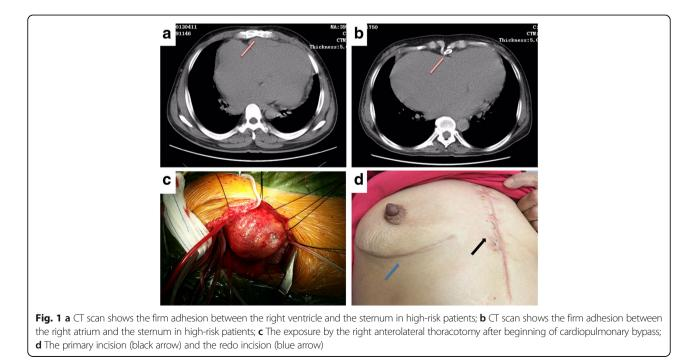

Table 1 Patients' demographic and preoperative clinical data

Variable	Mean ± SD or Number (%)		
Age(years)	51.3 ± 8.6		
Gender (n)			
Male	13 (54.2%)		
Female	11 (45.8%)		
Perivous operation time (n)			
1	22 (91.7%)		
2	2 (8.3%)		
Primary operation (n)			
Mitral valve repair	2		
Mitral valve replacement	18		
Aortic valve replacement	7		
Atrial septal defect repair	3		
Tricuspid valvuloplasty	9		
Coronary artery bypass grafting	3		
New York Heart Association class (n)			
Class III	15 (62.5%)		
Class IV	9 (37.5%)		
Mitral valve insufficiency (n)	5		
Tricuspid valve insufficiency (n)	21		
Atrial fibrillation (n)	22		
Left ventricular ejection fraction (%)	47.5 ± 13.2		
Left atrial diameter (mm)	79 ± 3.1		
Right atrial diameter (mm)	72 ± 25		
Cardiothoracic ratio (%)	69 ± 18		

females, 13 males, mean age 51.3  $\pm$  8.6 years) who underwent redo mitral and tricuspid valve surgery via right anterolateral thoracotomy. Two patients had already undergone two previous cardiac operations. Table 1 lists all primary operations. Five and Twenty one patients had mitral and tricuspid valve insufficiency, respectively. Twenty two patients had atrial fibrillation. Fifteen patients were in New York Heart Association Class III, and left 9 were in Class IV. Mean left ventricular ejection fraction was 47.5% and mean cardiothoracic ratio was 69%. Left and right atrial diameter were 79  $\pm$  3.1 and 72  $\pm$  25, respectively.

# **Operative characteristics**

Table 2 lists all category of operations. Most patients received tricuspid valve replacement. The patients were in the operating room for a mean of 268 min, and had an average duration of cardiopulmonary bypass and cross-clamp of 133 and 67 min, respectively. Moreover, the blood loss during operation was  $238 \pm 116$  ml, and the blood transfusion was  $325 \pm 246$  ml. The incision length was  $12.6 \pm 2.3$  cm (Fig. 1d). The intraoperative course was uneventful and no patient was converted to a full sternotomy.

Variable	Mean ± SD or Number (%)		
Category of operation (n)			
Mitral valve repair	1		
Mitral valve replacement	4		
Tricuspid valvuloplasty	2		
Tricuspid valve replacement	19		
Left atrial folding	5		
Total surgery (min)	268 ± 89		
Cardiopulmonary bypass (min)	133 ± 49		
Cross-clamp (min)	67 ± 34		
Blood loss during operation (ml)	238 ± 116		
Blood transfusion during operation (ml)	325 ± 246		
Incision length (cm)	12.6 ± 2.3		

# Outcomes and follow-up

Postoperative data was shown in Table 3. The chest drainage volume of the first 24 h was  $225 \pm 87$  mL, and there was no postoperative blood transfusion in 17 patients. There were 8 patients whose duration of mechanical ventilation exceeded 24 h and 12 patients whose intensive care unit stay time exceeded 3 days. Six patients received continuous renal replacement therapy for acute renal failure or oliguresis. Extracorporeal membrane oxygenation was performed in 4 patients for low output syndrome (3 patients) and severe hypoxemia. Two patients died for low output syndrome causing multisystem organ failure and lung hemorrhage causing uncontrollablepulmonary infection. The left 22 patients' postoperative hospital stay was  $16.4 \pm 7.9$  days.

Postdischarge follow-up information was obtained by follow-up clinc and telephone interview. The duration of follow-up ranged 6 to 42 months and follow-up rate was 100%. All the patients were surviving at the time of follow-up and willing to personally provide information regarding their functional status. There were no late deaths or cardiovascular accident during the follow-up.

Table 3	Postoperative	data d	of all	patients
---------	---------------	--------	--------	----------

riable Mean ± SD or Num	
Drainage at the first day (mL)	225 ± 87
Ventilator >24 h (n) 8 (33.3%)	
Intensive care unit stay >3 day (n)	12 (50%)
Continuous renal replacement therapy (n)	6 (25%)
Extracorporeal membrane oxygenation (n)	4 (16.7%)
Low output syndrome (n)	3 (12.5%)
Lung hemorrhage (n)	2 (8.3%)
Postoperative hospital stay (days)	16.4 ± 7.9
Mortality (%)	2 (8.3%)

# Discussion

More and more minimally invasive techniques for cardiac valve surgery have been proven comparable results to conventional techniques [9]. Therefore, there is a greater interest in less invasive approaches to the heart, especially when these alternative access routes decrease the surgical risk and also do not compromise the quality of surgery via the standard approach. Due to these findings, we performed redo mitral and tricuspid valve surgery through a less invasive right anterolateral thoracotomy in high-risk patients. This series documented 24 patients undergoing the less invasive technique for redo cardiac valve procedures.

As a result, the right anterolateral approach offered excellent visualization of the mitral and tricuspid valve structures due to a direct-line view [10]. Median sternotomy for access in reoperations of cardiac valve requires more extensive and time-consuming dissection of adhesions. Reentry via a sternotomy bears the potential risk of direct injury to the right atrium and ventricle and is associated with bleeding complications and blood transfusion requirements [1]. In case of previous coronary artery bypass conduits, venous and especially internal mammary artery grafts (in our series, three patients) are prone to injury during reintervention. Hemorrhage from the heart or great vessels during sternotomy for cardiac reoperations has been reported to occur in 3.6% to 4.3% of cases [2]. Approximately one third of these patients die [2]. Our current data have not reported any major hemorrhage or mortality associated with dissection of adhesions via right thoracotomy. In our group, indeed, which patients with a severe dilated atrium or ventricle or the location of patent bypass grafts, it was believed that this risk was even higher via a sternotomy [11].

However, the dissection of the ascending aorta to achieve aortic cross-clamping is a major concern in patients via the right anterolateral thoracotomy. In the present two cases, dissecting the ascending aorta for aortic cross-clamping was not possible due to severe adhesion or location of patent bypass graft. We therefore decided to apply a strategy involving hypothermic fibrillatory arrest without an aortic cross-clamp, which is known as the no-touch technique [12]. Adequate myocardial protection against both ischemic and distention injuries and reducing the risk of stroke are generally major concerns in left heart surgery performed under fibrillatory arrest [13]. In order to achieve successful myocardial protection, we opened the left atrium immediately upon fibrillation in order to keep the left ventricle decompensated. Moreover, carbon dioxide gas was infused into the operative field to ensure that air did not enter the systemic circulation, and the mean arterial perfusion pressure was maintained at over 30 mmHg in order to keep the aortic valve closed. Transesophageal echocardiography confirmed that no intracardiac air was present before cardioversion.

Moreover, poor exposure of the ventricles requires specific strategies regarding de-airing, pacing-wire insertion, and defibrillation. It is mandatory to allow the left heart to fill with blood before the atrial septum is closed completely. Only the aortic root is de-aired before the aortic cross-clamp is opened. The ventricular pacing wire is inserted on the empty heart during cardiopulmonary bypass. Defibrillation can be performed with preoperatively fixed external paddles.

Isolated reoperative tricuspid valve surgery is considered to be associated with high operative risk [4]. Although the operation may not be technically complicated, the increased risk is usually due to the fact that patients are referred for surgery late in their disease process. Such patients often have evidence of right heart failure and associated complications. It is unknown whether poor postoperative outcome is related to the severity of tricuspid regurgitation itself or to the poor overall status of such patients. In previous studies, hospital mortality ranged from 0% to 37% [14, 15]. However, mortality of our study was lower than that of previous studies, and prognosis of present study was better than that of previous studies. It was convincing that prevention of dissection of the right ventricle, is additionally protective against dilatation of the right ventricle after surgery that would result in poor right heart function. Our policy is to use bioprosthetic valves (Medtronic Hancock II or Carpentier-Edwards Perimount) for tricuspid valve replacement in all patients to avoid excessive anticoagulation, regardless of patient age or presence of a previously implanted mechanical prosthesis in the aortic and/or mitral position.

In this series, we found that a dual lumen endotracheal tube was necessary. There were two cases of pulmonary hemorrhage in our group at the early stage by using a single lumen intubation. It was caused by excessively compressing lung during dissecting adhesions of right atrium and ascending aorta. After that, we used a double lumen endotracheal tube to avoid excessive lung injury. As a result, there was no pulmonary hemorrhag by the double lumen endotracheal tube. Severe pulmonary dysfunction, as determined by the PO2/FiO2 ratio [16], is also a relative contraindication to the right thoracotomy approach. In the present series, two patients had preoperative severe pulmonary dysfunction. One died of lung hemorrhage causing uncontrollable pulmonary infection, another weaned from the ventilator required tracheostomy but recovered fully.

The blood loss and transfusion are denitely less using this approach, probably because of the avoidance of sternotomy. The added advantage of totally eradicating the risk of deep sternal infection is invaluable. Phrenic nerve damage, which is especially attributed to right anterolateral thoracotomy, was not seen in our series. Since the nerve is always easily visible, there should not be incidental damage. Moreover, the intact thorax offers earlier mobilization and return to daily life activities [6].

# Limitations

The current study has some limitations. First, our patient population is small because of the rarity of patients requiring a redo cardiac valve surgery with a high-risk resternotomy. Second, the heterogeneity of this group of patients with regard to demographics, prior surgery, preoperative cardiac function, and comorbid conditions makes risk adjustment impossible, so we did not do a case–control study between the right anterolateral thoracotomy and the resternotomy. Moreover, we accept that different valve reoperative status of the patient can have a profound influence on the surgical outcome [17].

# Conclusion

The right anterolateral thoracotomy has become a standard approach for redo mitral and tricuspid valve surgery in high-risk patients at our institution. It avoids a high-risk resternotomy, and can be performed safely and reduces the possibility of injury to the heart.

# **Additional file**

Additional file 1: Original data. (XLSX 54 kb)

#### Acknowledgements

We thank Dr. Yonghong Liu for collecting clinical data for this study.

#### Funding

This work was supported in part by Jiangsu Provincial Medical Youth Talent [QNRC2016034], Jiangsu Province Health Department Program Grant [Z201411], Key Project supported by Medical Science and technology development Foundation, Nanjing Department of Health [JQX14006].

## Availability of data and materials

We provide "availability of original data and material" in "Additional file 1" section.

#### Authors' contributions

HC participated in the design of the operation and drafted the manuscript. QZ did most operations and helped to draft the manuscript. FF participated most operations and performed the statistical analysis. YX participated most operations and interpreted the data. JP did some operations and revised the paper. DW conceived of the study and participated in the design of the operation. All authors read and approved the final manuscript.

## Ethics approval and consent to participate

The study was conducted according to the Helsinki Declaration and approved by the ethics committee of Nanjing University. Written informed consent was signed by all patients.

## Consent for publication

This manuscript has been reviewed and approved by all the co-authors, and has not been submitted to any other journals for consideration for publication.

The authors declare that they have no competing interests.

#### **Publisher's Note**

Springer Nature remains neutral with regard to jurisdictional claims in published maps and institutional affiliations.

#### Received: 22 April 2017 Accepted: 29 August 2017 Published online: 21 September 2017

#### References

- Park CB, Suri RM, Burkhart HM, Greason KL, Dearani JA, Schaff HV, et al. Identifying patients at particular risk of injury during repeat sternotomy: analysis of 2555 cardiac reoperations. J Thorac Cardiovasc Surg. 2010; 140:1028–35.
- Ghoreishi M, Dawood M, Hobbs G, Pasrija C, Riley P, Petrose L, et al. Repeat sternotomy: no longer a risk factor in mitral valve surgical procedures. Ann Thorac Surg. 2013;96:1358–65.
- Roselli EE, Pettersson GB, Blackstone EH, Brizzio ME, Houghtaling PL, Hauck R, et al. Adverse events during reoperative cardiac surgery: frequency, characterization, and rescue. J Thorac Cardiovasc Surg. 2008;135:316–23.
- Pfannmüller B, Moz M, Misfeld M, Borger MA, Funkat AK, Garbade J, et al. Isolated tricuspid valve surgery in patients with previous cardiac surgery. J Thorac Cardiovasc Surg. 2013;146:841–7.
- Arcidi JM Jr, Rodriguez E, Elbeery JR, Nifong LW, Efird JT, Chitwood WR Jr. Fifteen-year experience with minimally invasive approach for reoperations involving the mitral valve. J Thorac Cardiovasc Surg. 2012;143:1062–8.
- Romano MA, Haft JW, Pagani FD, Bolling SF. Beating heart surgery via right thoracotomy for reoperative mitral valve surgery: a safe and effective operative alternative. J Thorac Cardiovasc Surg. 2012;144:334–9.
- Chaikriangkrai K, Maragiannis D, Belousova T, Little S, Nabi F, Mahmarian J, et al. Clinical Utility of Multidetector Computed Tomography in Redo Valve Procedures. J Card Surg. 2016;31:139–46.
- Gammie JS, Sheng S, Griffith BP, Peterson ED, Rankin JS, O'Brien SM, et al. Trends in mitral valve surgery in the United States: results from the Society of Thoracic Surgeons Adult Cardiac Surgery Database. Ann Thorac Surg. 2009;87:1431–7.
- Lamelas J, Nguyen TC. Minimally Invasive Valve Surgery: When Less Is More. Semin Thorac Cardiovasc Surg. 2015;27:49–56.
- Guedes MA, Pomerantzeff PM, Brandão CM, Vieira ML, Grinberg M, Stolf NA. Mitral valve surgery using right anterolateral thoracotomy: is the aortic cannulation a safety procedure? Rev Bras Cir Cardiovasc. 2010;25:322–5.
- Imran Hamid U, Digney R, Soo L, Leung S, Graham AN. Incidence and outcome of re-entry injury in redo cardiac surgery: benefits of preoperative planning. Eur J Cardiothorac Surg. 2015;47:819–23.
- 12. Kitamura T, Stuklis RG, Edwards J. Redo mitral valve operation via right minithoracotomy–"no touch" technique. Int Heart J. 2011;52:107–9.
- Petracek MR, Leacche M, Solenkova N, Umakanthan R, Ahmad RM, Ball SK, et al. Minimally invasive mitral valve surgery expands the surgical options for high-risks patients. Ann Surg. 2011;254:606–11.
- Bernal JM, Morales D, Revuelta C, Llorca J, Gutiérrez-Morlote J, Revuelta JM. Reoperations after tricuspid valve repair. J Thorac Cardiovasc Surg. 2005;130:498–503.
- McCarthy PM, Bhudia SK, Rajeswaran J, Hoercher KJ, Lytle BW, Cosgrove DM, et al. Tricuspid valve repair: durability and risk factors for failure. J Thorac Cardiovasc Surg. 2004;127:674–85.
- Braxton JH, Higgins RS, Schwann TA, Sanchez JA, Dewar ML, Kopf GS, et al. Reoperative mitral valve surgery via right thoracotomy: decreased blood loss and improved hemodynamics. J Heart Valve Dis. 1996;5:169–73.
- Murzi M, Miceli A, Di Stefano G, Cerillo AG, Farneti P, Solinas M, et al. Minimally invasive right thoracotomy approach for mitral valve surgery in patients with previous sternotomy: a single institution experience with 173 patients. J Thorac Cardiovasc Surg. 2014;148:2763–8.